

RX COLUMNA CERVICAL



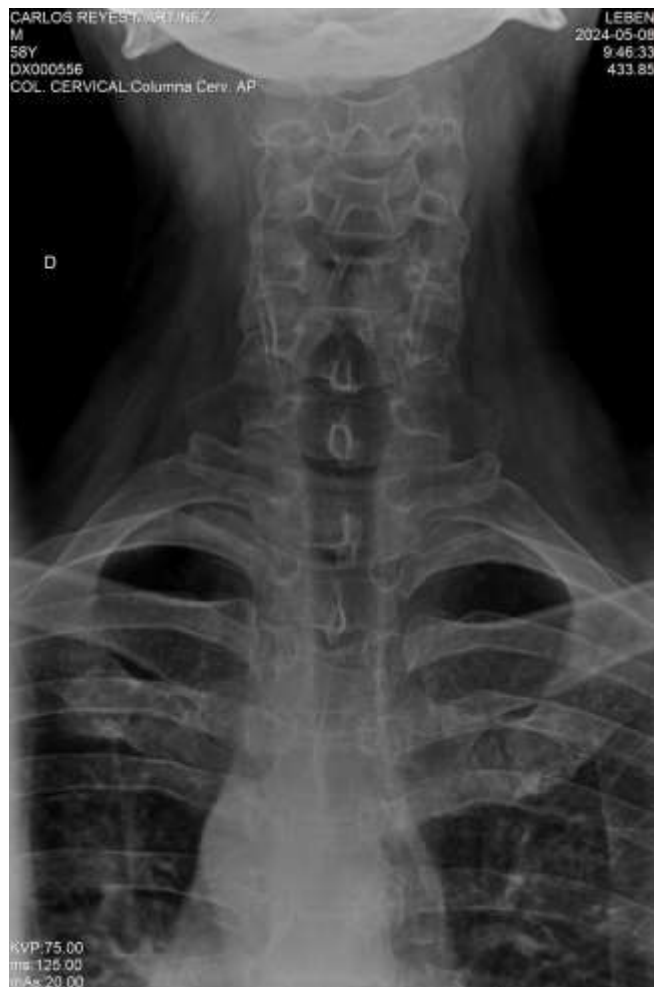

LATERAL COLUMN CERVICAL



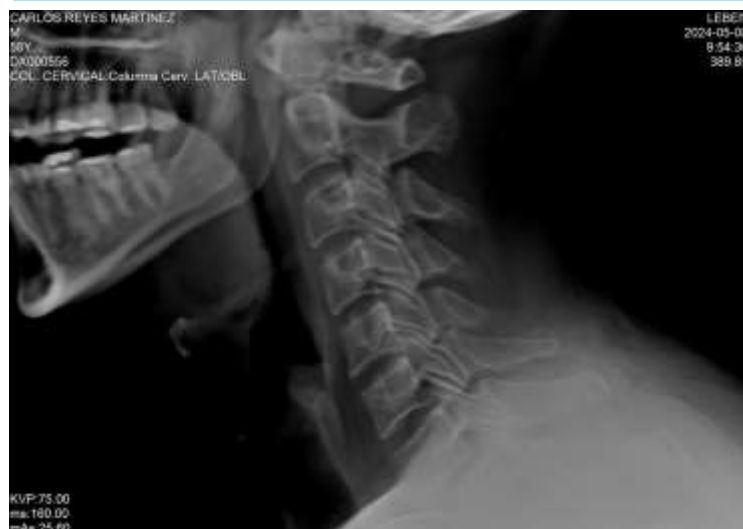

RX AP HOMBRO DERECHO



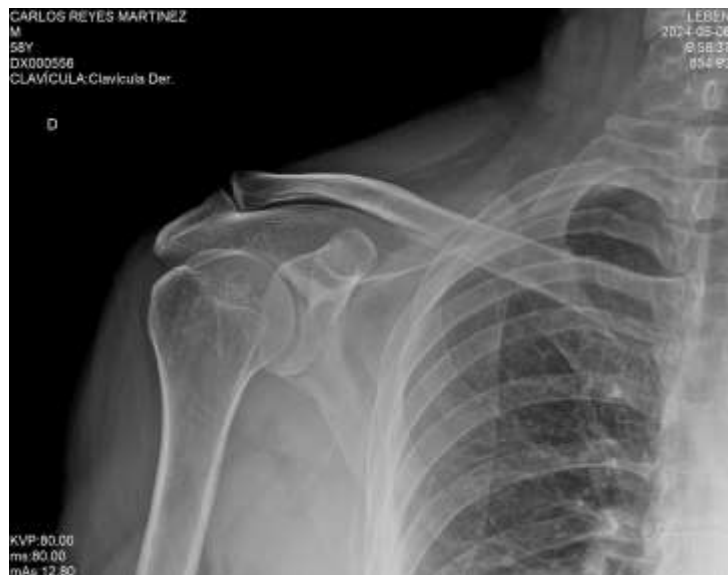

CARLOS REYES MARTINEZ
M
58Y
DX000556
TÓRAX:Tórax PA

LEBEN
2024-05-08
10:02:29
876.93

KVP:93.00
ms:80.00
mAs:10.00

