

AP COLUMNA LUMBAR



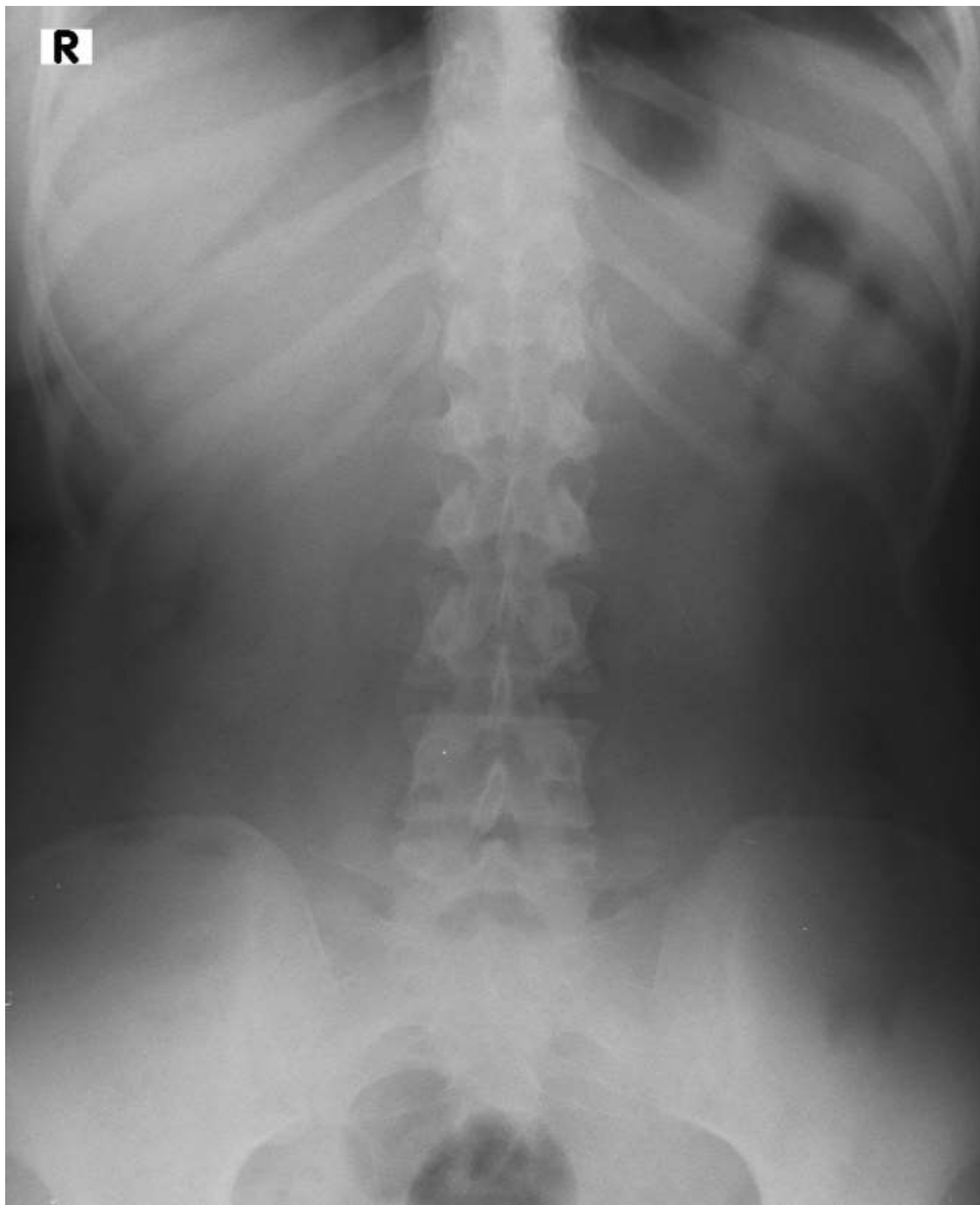

LAT COLUMNA LUMBAR

R

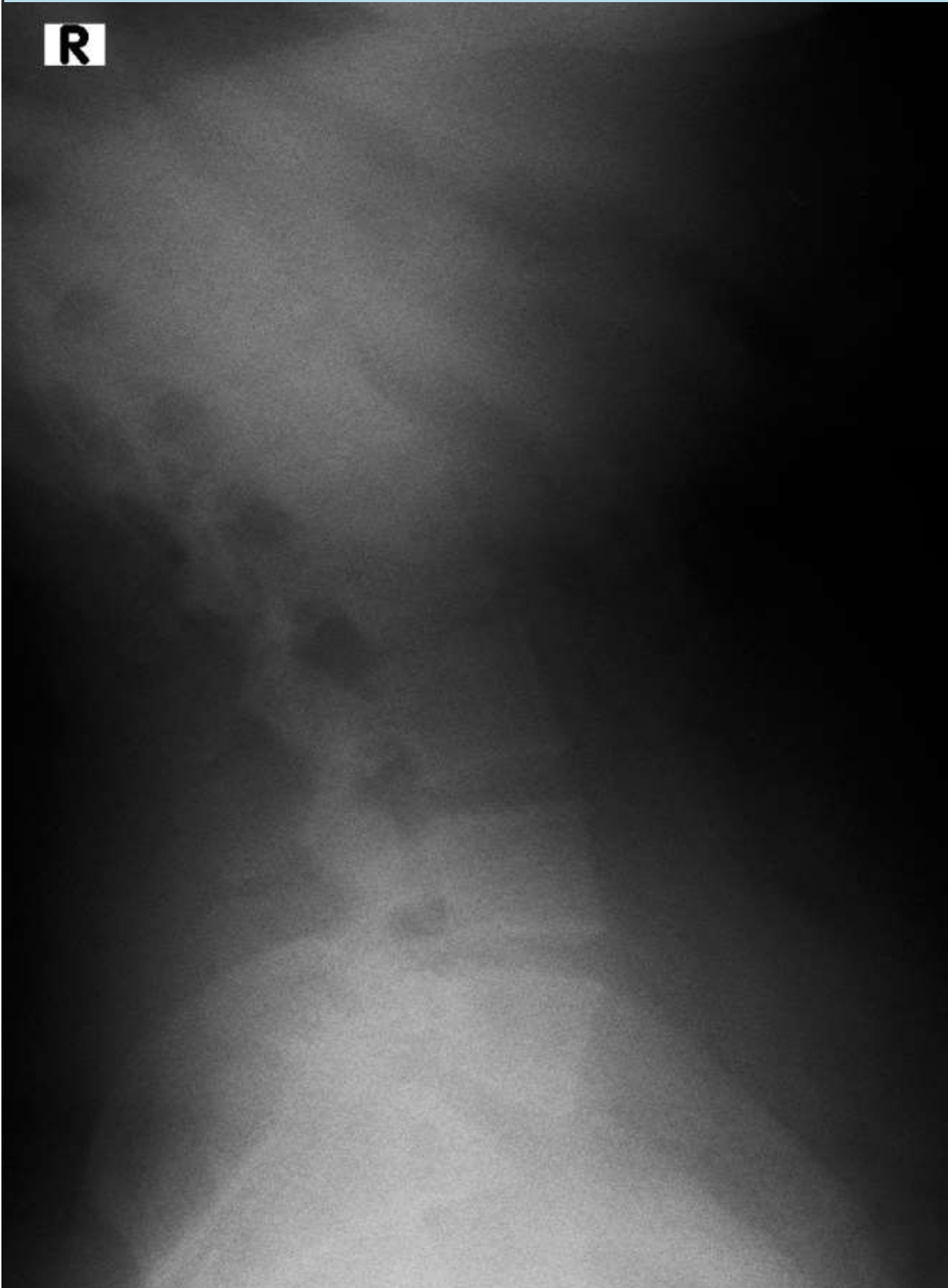

A lateral X-ray of the lumbar spine. The image is mostly obscured by a large black rectangular area, likely a redaction or a very dark scan. The visible portion shows the bony structures of the spine, including the vertebrae and intervertebral discs. The label 'R' in the top left corner indicates the right side of the patient.

PA TORAX

