AP COLUMNA LUMBAR

R

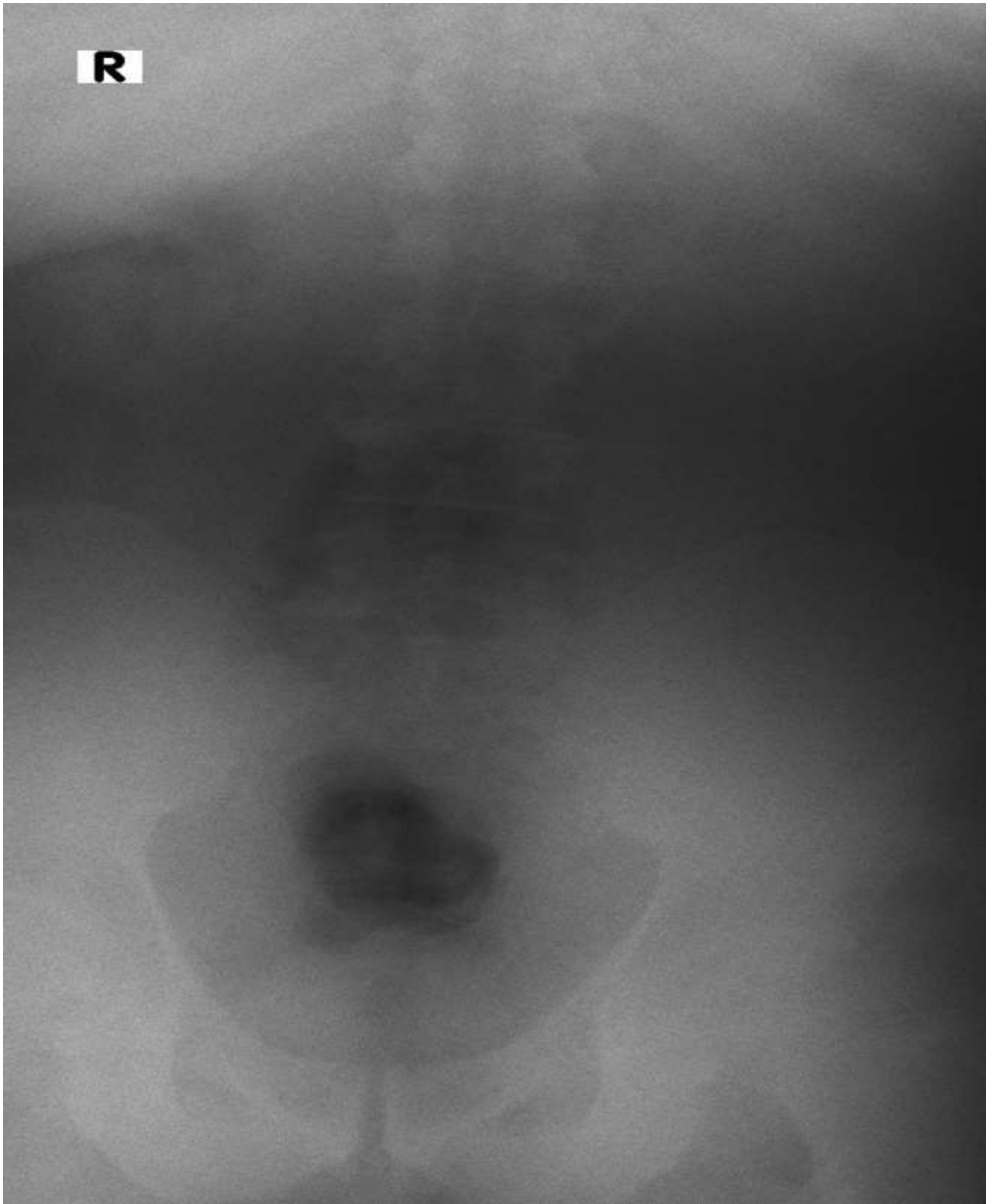

A grayscale X-ray image of the lumbar spine in the anteroposterior (AP) view. The image is very dark and blurry, making the anatomical details difficult to discern. A white box with the letter 'R' is in the top left corner.

LAT COLUMNNA LUMBAR



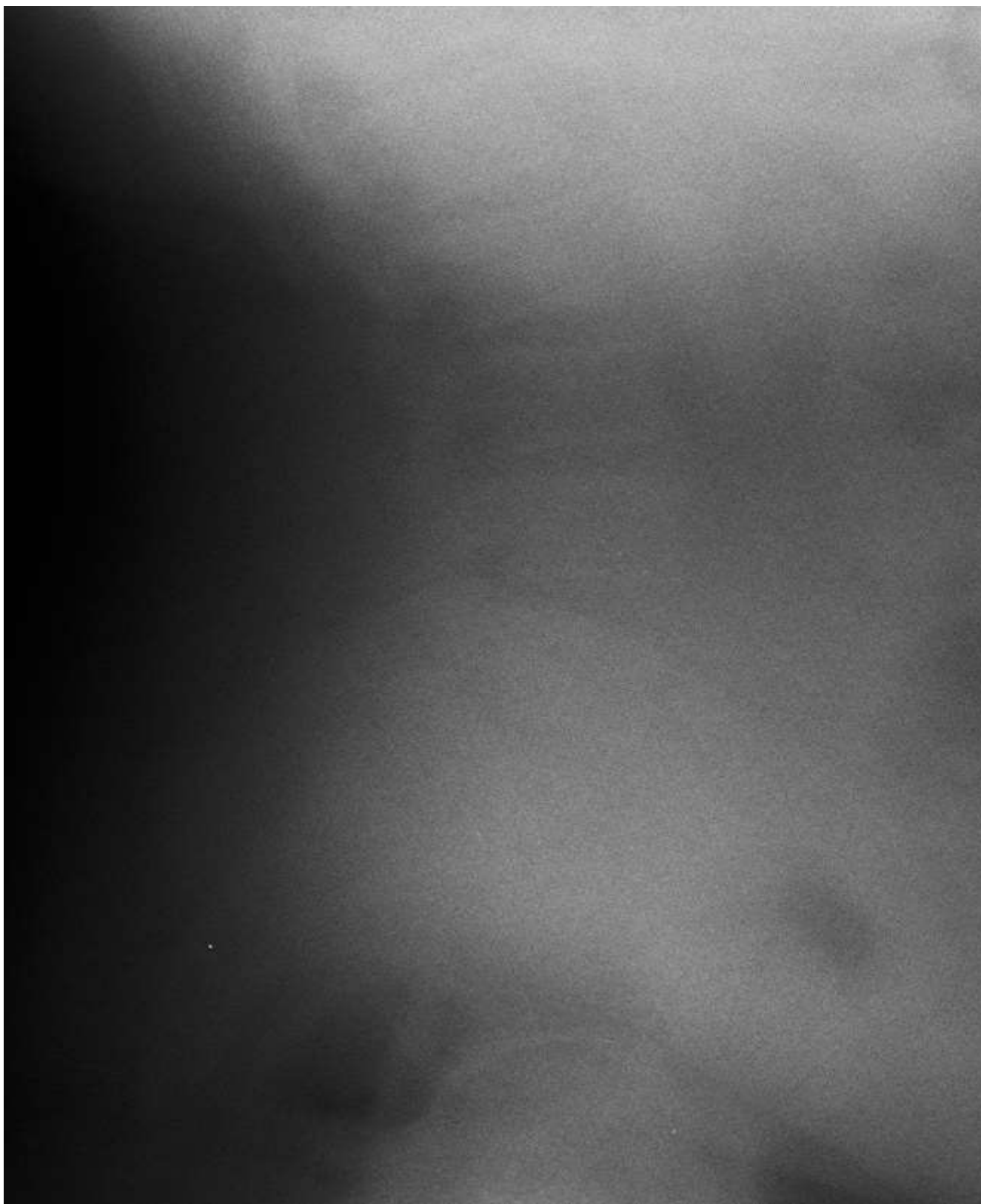

PA TORAX

