AP COLUMNNA LUMBAR

R

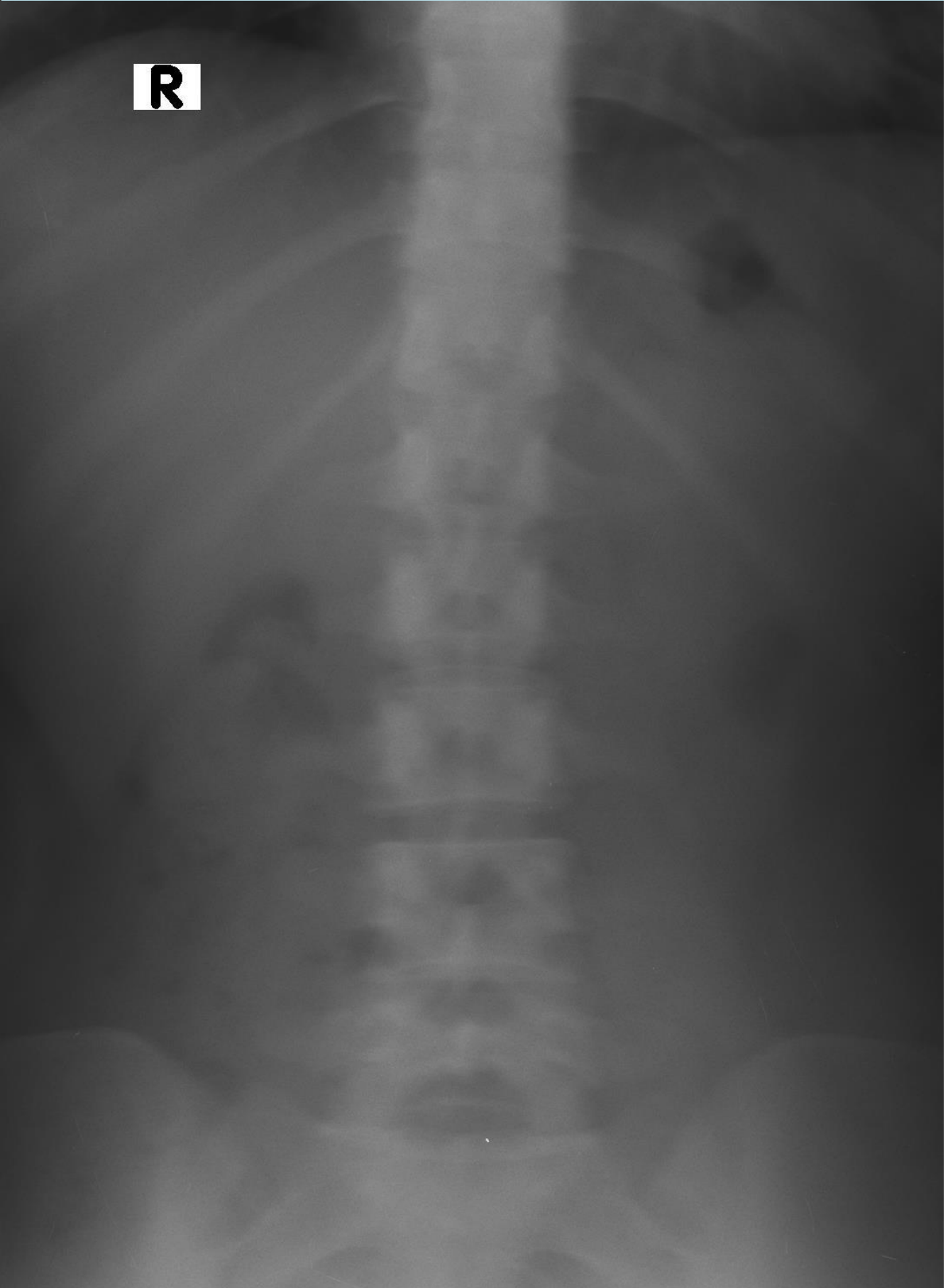

An anteroposterior (AP) X-ray of the lumbar spine. The image shows the vertebral bodies and intervertebral discs of the lower back. A white box with the letter 'R' is placed in the upper left corner of the image area. The spine appears relatively straight with some degenerative changes visible in the lower lumbar region.

LAT COLUMNA LUMBAR



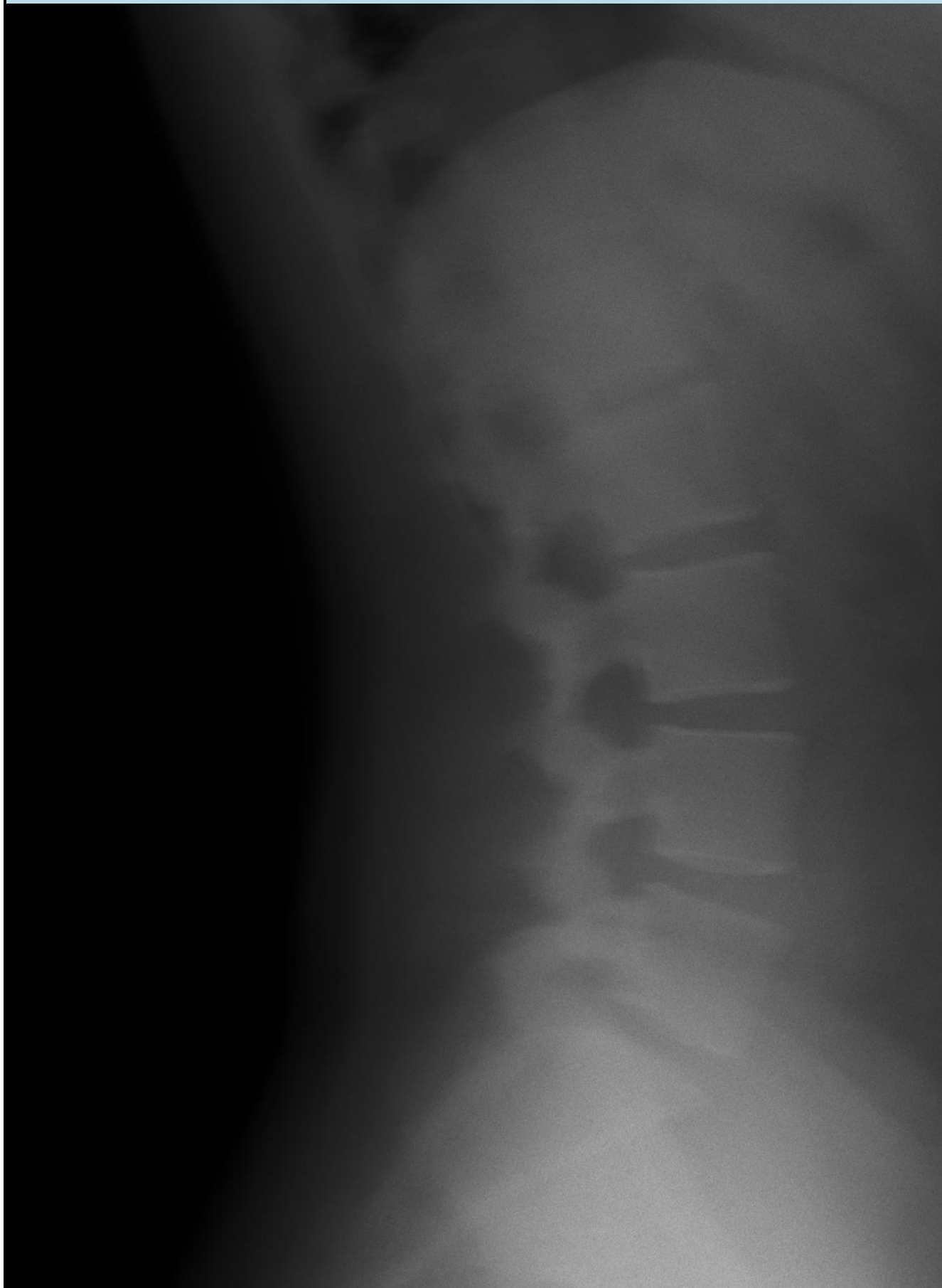

PA TORAX

